



Sleeve Gastrectomy Revised to Micropouch RNY Gastric bypass and Cruroplasty due to giant hiatal hernia and GERD after 5 years of Follow Up



DR. BATUHAN TOZAKOGLU

DR. HALIT EREN TASKIN

Assoc. Prof. Surgery Istanbul University Cerrahpasa

Faculty of Medicine

President of Young IFSO (2019-2022)

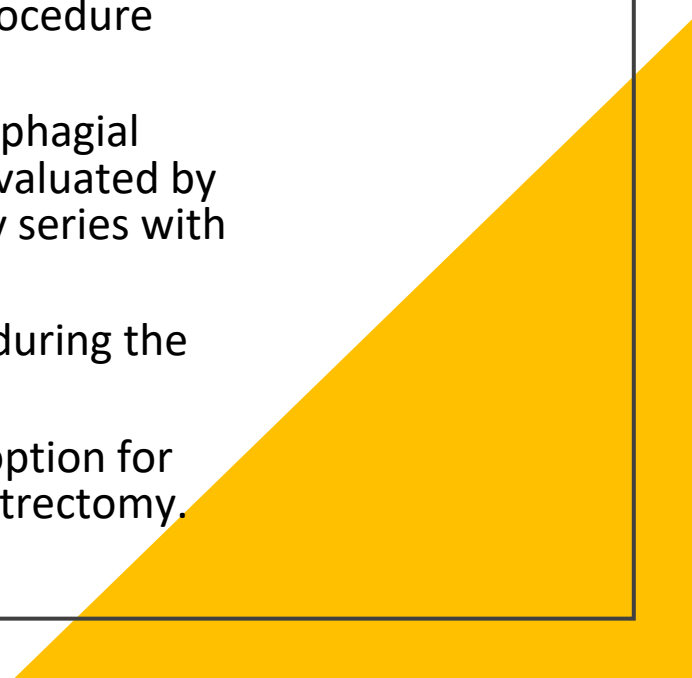
tozakoglu@gmail.com

Conversion of Sleeve gastrectomy to micro pouch Roux-en-y Gastric Bypass with posterior crural repair due to severe GERD

Halit Eren Taskin MD

Batuhan Tozakoglu MD

Take Home message:

- All patients should undergo Upper-GI endoscopy before any bariatric/metabolic surgery procedure and preferably by surgeons.
 - If there is any symptoms of GERD and esophageal motility disorder, the disease should be evaluated by esophageal manometry and Upper GI-Xray series with contrast in addition to gastroscopy.
 - Hiatal hernias should always be repaired during the primary and secondary surgeries.
 - RNY gastric bypass still remains the best option for treating intractable GERD after sleeve gastrectomy.
- 
- A large yellow triangle is positioned in the bottom right corner of the slide, pointing towards the top right.

Thank you for your attention!